

EUR Research Information Portal

A neonate with a unique non-Down syndrome transient proliferative megakaryoblastic disease

Published in:
Pediatric Blood & Cancer

Publication status and date:
Published: 01/01/2017

DOI (link to publisher):
[10.1002/pbc.26230](https://doi.org/10.1002/pbc.26230)

Document Version
Publisher's PDF, also known as Version of record

Citation for the published version (APA):

Bertrums, EJM., Buijs, A., van Grotel, M., Dors, N., de Rooij -, J., de Haas, V., Hopman, S., Jongmans, MCJ., Zwaan, C. M., & Van den Heuvel - Eibrink, M. (2017). A neonate with a unique non-Down syndrome transient proliferative megakaryoblastic disease. *Pediatric Blood & Cancer*, 64(3), Article UNSP e26230. <https://doi.org/10.1002/pbc.26230>

[Link to publication on the EUR Research Information Portal](#)

Terms and Conditions of Use

Except as permitted by the applicable copyright law, you may not reproduce or make this material available to any third party without the prior written permission from the copyright holder(s). Copyright law allows the following uses of this material without prior permission:

- you may download, save and print a copy of this material for your personal use only;
- you may share the EUR portal link to this material.

In case the material is published with an open access license (e.g. a Creative Commons (CC) license), other uses may be allowed. Please check the terms and conditions of the specific license.

Take-down policy

If you believe that this material infringes your copyright and/or any other intellectual property rights, you may request its removal by contacting us at the following email address: openaccess.library@eur.nl. Please provide us with all the relevant information, including the reasons why you believe any of your rights have been infringed. In case of a legitimate complaint, we will make the material inaccessible and/or remove it from the website.

A neonate with a unique non-Down syndrome transient proliferative megakaryoblastic disease

Eline J. M. Bertrums^{1,6} | Arjan Buijs⁵ | Martine van Grotel¹ | Natasja Dors⁴ |
 Jasmijn D. E. de Rooij³ | Valerie de Haas² | Sanne Hopman⁵ | Marjolijn C. J. Jongmans⁵ |
 C. M. Zwaan³ | Marry M. van den Heuvel-Eibrink^{1,4,6}

¹Princess Máxima Center for Pediatric Oncology, Utrecht, The Netherlands

²Dutch Childhood Oncology Group (SKION), The Hague, The Netherlands

³Erasmus MC-Sophia Children's Hospital, Rotterdam, The Netherlands

⁴Department of Pediatrics, Catharina Hospital, Eindhoven, The Netherlands

⁵Department of Genetics, University Medical Center, Utrecht, The Netherlands

⁶University of Utrecht, Utrecht, The Netherlands

Correspondence

Marry M. van den Heuvel-Eibrink, Princess Máxima Center for Pediatric Oncology, Room KE.01.129.2, Postbus 85090, 3508 AB Utrecht, The Netherlands.

Email: m.m.vandenheuvel-eibrink@prinsesmaximacentrum.nl

Abstract

Transient myeloproliferative disorder (TMD) is a leukemia type that occurs typically in newborns. In Down syndrome, TMD is referred to as transient abnormal myelopoiesis (TAM).³² Recently, transientness has also been reported in acute myeloid leukemia patients with germline trisomy 21 mosaicism, and even in cases with somatic trisomy 21, with or without *GATA1* mutations. TMD cases without trisomy 21 are rare, and recurrent genetic aberrations that aid in clinical decision-making are scarcely described. We describe here a TMD patient without trisomy 21 or *GATA1* mutation in whom single-nucleotide polymorphism analysis of leukemic blasts revealed a novel combined submicroscopic deletion (5q31.1–5q31.3 and 8q23.2q24).

KEYWORDS

Down syndrome, *EXT1*, *GATA1*, non-Down syndrome, transient abnormal myelopoiesis, transient myeloproliferative disorder, transient leukemia, transient myeloproliferative disease, trisomy 21

1 | INTRODUCTION

Transient myeloid leukemia occurs typically in newborns with Down syndrome (DS) and is classified by the WHO as transient abnormal myelopoiesis (TAM).^{28,32} Clinical characteristics of TAM vary from asymptomatic presentation to serious conditions with hepatosplenomegaly, breathing problems and hemorrhage, based on megakaryocytic hyperproliferation, leukocytosis, anemia and thrombocytopenia.^{1,20,28,31,34} Germline trisomy 21 and prenatal acquired somatic *GATA1* mutations are considered to be pathognomic for TAM.^{1–3,29,31} More recently, transient leukemia has also been reported in patients with germline trisomy 21 mosaicism and even with somatic trisomy 21, with or without *GATA1* mutations.^{2,3}

Non-DS transient myeloid leukemia without germline or somatic trisomy 21 is very rare, and these cases are challenging with

regard to clinical decision-making, as the alternative to a watch-and-wait strategy is highly intensive treatment. TMD has mainly been described in hyperproliferative germline *RAS*-mutated transient juvenile myelomonocytic leukemia (JMML) or oligoclonal monoblastic TMD cases with germline *THPO* gene mutations.^{4,20} In addition, transient myelomonocytic leukemia harboring t(8;16) has been reported.⁵ In transient non-DS acute myeloid leukemia (AML) M7 cases without any trisomy 21, only trisomy 12 and subclonal deletions of chromosome 7, 8 and 13 have been reported. We describe here a non-DS TMD patient without (subclonal) trisomy 21 in whom single-nucleotide polymorphism (SNP) analysis of leukemic blasts revealed a novel submicroscopic genetic aberration.

2 | CASE REPORT

We screened the patient (35,5/7 weeks gestation) at the age of 12 days with myeloid blasts in peripheral blood (PB) (Fig. 1), without phenotypical DS suspicion, hepatosplenomegaly, or other clinical leukemia signs. Mild dysmorphic signs included straight eyebrows, merging into the lateral hairlines, a long philtrum and thin upper vermillion of the

Abbreviations: AMKL, acute megakaryoblastic leukemia; AML, acute myeloid leukemia; BM, bone marrow; CN-LOH, copy-neutral loss-of-heterozygosity; CN-loss, copy number loss; DS, Down syndrome; FISH, fluorescence in situ hybridization; JMML, juvenile myelomonocytic leukemia; PB, peripheral blood; PCR, polymerase chain reaction; SNP, single-nucleotide polymorphism; TAM, transient abnormal myelopoiesis; TMD, transient myeloproliferative disorder; WBC, white blood cells.

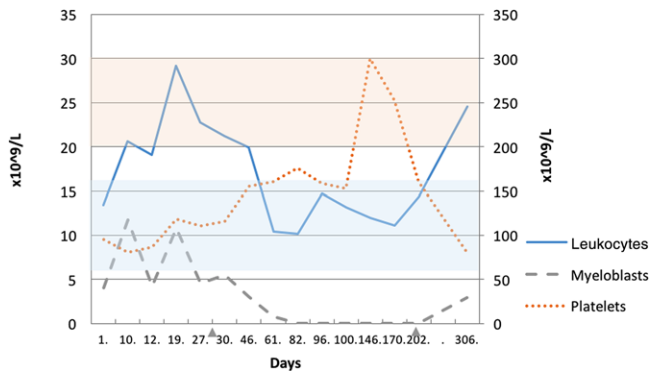

FIGURE 1 Peripheral blood cell counts over time (days) in TMD patient described in the report. This indicates BM analysis. Platelets rise while myeloblasts and leukocytes (absolute numbers) are returning to normal values over time. At birth: maximum hemoglobin 22.7 g/dl, platelets $95 \times 10^9 \text{ l}^{-1}$, leukocytes $13.4 \times 10^9 \text{ l}^{-1}$, blast cells 30%. At presentation (day 12): platelets $87 \times 10^9 \text{ l}^{-1}$, leukocytes $19.1 \times 10^9 \text{ l}^{-1}$, blast cells 20% in PB, 30% in BM and immunophenotyping showed weak expression of CD4 and CD45 and partly expression of CD33, CD36, CD41 and CD61; CD13 was not expressed. Day 306 is time of relapse.

lip. Details on blood counts and immunophenotyping of PB and bone marrow (BM) at birth and day 12 are depicted in Fig. 1.

Conventional karyotyping (32 metaphases) and fluorescence in situ hybridization (FISH) analysis using a chromosome 21-specific probe LSI 21 (Abbott, Downers Grove, Illinois) (100 metaphases) on phytohemagglutinin stimulated PB T-lymphocytes revealed normal female karyotype (46,XX) without (mosaic) trisomy 21; t(15;17), t(8;21), inv(16), t(16;16), t(4;11), t(9;11), t(11;19), t(10;11) and young age-related translocations t(8;16), t(7;12) and *KMT2A*-fusion transcripts were absent. In addition, no *GATA1*, *THPO*, *NPM1*, *FLT3-ITD*, *C-KIT*, *CEPBA*, *WT1* or *RAS* gene mutations were identified. Specific acute megakaryoblastic leukemia (AMKL) related fusion genes (i.e. *NUP98/KDM5A*, *NUP98/NSD1*, *KAT6A/CREBBP*, *CBFA2T3/GLIS2*, *RBM15/MKL1* and *MXN/ETV6*) were not found. *GATA1* mutation analysis (with detection limit of 5% in our hands) was negative.

The premature state of the child, the absence of clinical signs and the absence of genetic/molecular aberrations associated with AML/JMML encouraged us to choose the careful watch-and-wait strategy by consensus of the pediatric oncology team. The non-DS AMKL clone resolved spontaneously and at the age of 4 months, blood counts had completely recovered and no clone could be identified by SNP analysis anymore (Fig. 1). The cytogenic clone was no longer present at days 83 and 132 (BM).

Based on the lack of recurrent aberrations by standard analysis, an extended search for genomic alterations was performed using CytoSNP-850K SNP array analysis (build Hg 19 BlueGnome®, Illumina Inc., San Diego, California) of PB (day 17/day 83) and BM (day 26/day 132). Copy number loss (CN-loss) of a 10.6 Mb region on chromosome 5 (breakpoints, bands 5q31.1 and 5q31.3; minimally deleted region 130,813,377-141,386,638(hg19), including the *EGR1* gene) and CN-loss of a 17.0 Mb region on chromosome 8 (breakpoints, bands 8q23.1 and 8q24.13; minimally deleted region 108,408,

409-125,438,835, including the *EXT1* gene) were both identified in approximately 30% of PB blasts (day 17) and 10% of BM blasts (day 26) (Fig. 2 and Supplementary Fig. S1). FISH analysis using 5q31(*EGR1*) and 8q24(*EXT1*) probes on metaphases (cultured PB, day 17) demonstrated cryptic del(5)q and del(8)q to be within the same clone (data not shown). At days 83, 132 and 211, there was no longer evidence in this patient for these deletions (PB and BM), demonstrating the somatic nature of these subclonal, potential drivers of malignant hematopoiesis and consistent with the transient nature of the AMKL.

At the age of 11 months, the patient developed AML M7 (47% leukemic blasts, PB). Using chromosome banding, FISH and SNP analyses (BM), the 8q24 clone was identified with a clonal evolution (additional trisomy chromosome 6 and trisomy chromosome 19, 20% mosaicism), as well as a second independent clone with copy-neutral loss-of-heterozygosity (acquired uniparental disomy) of the long arm of chromosome 5 (from band 5q11.2 to 5qter), with ~25% mosaic (Fig. 2c), but 5q31.1-5q31.3 negative. Currently, 4 months later, the patient is in complete remission and MRD-negative after two cycles of standard AML induction treatment.

3 | DISCUSSION

The differential diagnosis of myeloid hyperproliferation in infants includes JMML, AML (mainly FAB-M4, M5 and M7), TAM (DS) and other types of TMD.^{6,35,36} The challenge in clinical practice is to separate transient from aggressive infant leukemia types that require immediate intensive treatment. This discrimination can be hard in patients who do not reveal typical genetic aberrations.

In our patient, a megakaryoblastic clone (AML-FAB-M7) was identified in the absence of a *GATA1* mutation and (mosaic) trisomy 21. The possible option of transient leukemia (i.e. TMD) always needs to be considered in such young children, especially in DS cases, in which case, it is referred to as TAM.³² In non-DS TMD, only a few other recurrent somatic or germline aberrations have been described. In patients with non-M7-non-DS TMD, these include somatic t(8;16), trisomy 12 with *GATA1* mutation, del(8)(q23.q24), del(5q) and del(13)(q13;q31), as well as germline *THPO* mutations and del(13)(q12.11) aberrations. In our patient, TMD-related aberrations and lack of clinical features allowed to carefully watch-and-wait, but only after excluding typical somatic translocations associated with aggressive AML M7.⁷

Currently, a clinical guideline for suspected TMD cases including genetic aberrations is being developed by the International Berlin-Frankfurt-Müster-AML Study Group, based on a worldwide collection of clinical and genetic data and reviewed literature (Supplementary Table S1). We here show that, in addition to conventional genetic testing such as karyotyping and mutational analyses, further genome-wide analysis can aid in the confirmation of monoclonality in rare individual non-DS TMD cases.

In our patient SNP array analysis at presentation revealed a somatic cryptic deletion(5)(q31.1-q31.3), including the *EGR1* gene. It is conceivable that the submicroscopic *EGR1* gene size hampered the detection of this aberration by conventional karyotyping. Future evaluations of

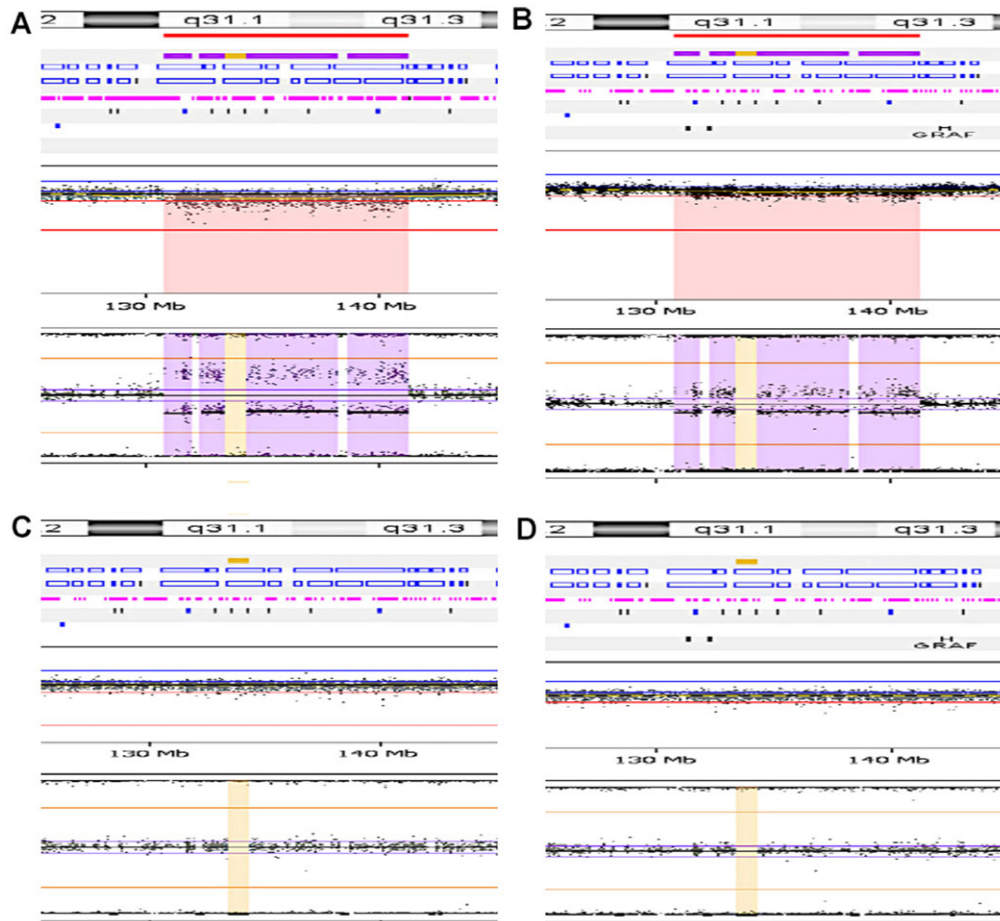

FIGURE 2 SNP array profiles depicting the somatic 10.6 Mb 5q31.1q31.3 deletions during time. A. PB at day 17 B. BM at day 26 C. PB at day 83 D. BM at day 132. PB, peripheral blood; BM, bone marrow; CN, copy number; BAF, bi-allele frequency. Somatic deletions are highlighted in pink, subsequent alterations in BAF, indicative for the percentage of mosaicism, in purple, and regions with constitutional loss-of-heterozygosity (LOH) >5 Mb in yellow.

more infant AML cases are necessary to reveal the recurrence and relevance of this gene for leukemogenesis in TMD.

The other identified aberration was $\text{del}(8)(\text{q}23.2\text{q}24)$, which was previously described once in TMD.⁸ This deletion harbors the *EXT1* gene, which encodes a glycoprotein that enhances cellular growth, adhesion, invasiveness and metastatic potential.⁹ *EXT1* is considered to be a tumor suppressor gene, and *EXT1* downregulation by hypermethylation of the *EXT1* promoter has been shown to reduce heparan sulphate synthesis, thereby deregulating hematopoiesis.³⁷ Interestingly, one previous study in DS patients addressed the role of *EXT1* hypermethylation in the progression of TMD to DS-AMKL.¹⁰ The fact that clonal evolution (+6,+19) at time of AML recurrence in our patient at the age of 11 months occurred in the clone harboring 8q(q23.2q24) is suggestive of a leukemia-driving role of aforementioned genes at that hotspot. This is underscored by the fact that the AML M7 presented transiently with one clone containing both the 5q- and 8q-, whereas at reemergence the leukemia was biclonal: one clone with a *de novo* acquired uniparental disomy 5q (25% mosaic) and one clone with 8q- (no 5q-, +19,+6 [20% mosaicism]).

Hence, we add combined 8(q23.2q24) and 5(q31.1q31.3) deletions to the list of recurrent aberrations in which “watch-and-wait” could be considered in neonatal AMKL cases (Supplementary Table S1) with-

out trisomy 21 and mutated *GATA1*. It needs to be confirmed whether such cases are at substantial risk to develop leukemia at a later stage and what drives this clonal evolution. Therefore, ongoing international collaboration remains important.

CONFLICT OF INTEREST

The authors declare that there is no conflict of interest.

REFERENCES

- Roy A, Roberts I, Norton A, Vyas P. Acute megakaryoblastic leukaemia (AMKL) and transient myeloproliferative disorder (TMD) in down syndrome: A multi-step model of myeloid leukaemogenesis. *Br J Haematol*. 2009;147(1):3–12. doi:10.1111/j.1365-2141.2009.07789.x
- Takahashi T, Inoue A, Yoshimoto J, et al. Transient myeloproliferative disorder with partial trisomy 21. *Pediatr Blood Cancer*. 2015;62:2021–2024.
- Polski JM, Galambos C, Gale GB, Dunphy CH, Evans HL, Batanian JR. Acute megakaryoblastic leukemia after transient myeloproliferative disorder with clonal karyotype evolution in a phenotypically normal neonate. *J Pediatr Hematol Oncol*. 2002;24(1):50–54.
- Apollonsky N, Shende A, Ouansafi I, Brody J, Atlas M, Aygun B. Transient myeloproliferative disorder in neonates with and without down syndrome: A tale of 2 syndromes. *J Pediatr Hematol Oncol*. 2008;30(11):860–864. doi:10.1097/MPH.0b013e31818a953e

5. Coenen EA, Zwaan CM, Reinhardt D, et al. Pediatric acute myeloid leukemia with t(8;16)(p11;p13), a distinct clinical and biological entity: A collaborative study by the International-Berlin-Frankfurt-Munster AML-study group. *Blood*. 2013;122(15):2704–2713. doi:10.1182/blood-2013-02-485524
6. de Vries AC, Zwaan CM, van den Heuvel-Eibrink MM. Molecular basis of juvenile myelomonocytic leukemia. *Haematologica*. 2010;95(2):179–182. doi:10.3324/haematol.2009.016865
7. De Rooij MDJ, Masetti MDR, van den Heuvel-Eibrink MM, et al. Prognostic relevance of recurrent genetic aberrations in pediatric acute megakaryoblastic leukemia. *Blood*. 2015;126:2598.
8. Schifferli A, Hitzler J, Bartholdi D, et al. Transient myeloproliferative disorder in neonates without down syndrome: Case report and review. *Eur J Haematol*. 2015;94(5):456–462. doi:10.1111/ejh.12382
9. McCormick C, Leduc Y, Martindale D, et al. The putative tumour suppressor EXT1 alters the expression of cell-surface heparan sulfate. *Nat Genet*. 1998;19(2):158–161. doi:10.1038/514
10. Nikolaev SI, Santoni F, Vannier A, et al. Exome sequencing identifies putative drivers of progression of transient myeloproliferative disorder to AMKL in infants with down syndrome. *Blood*. 2013;122(4):554–561. doi:10.1182/blood-2013-03-491936
11. Basu B, Gupta V. Transient myeloproliferative disorder with trisomy 12. *Pediatr Hematol Oncol*. 2010;27(3):233–236. doi:10.3109/088801010903536193
12. Houwing ME, Koopman-Coenen EA, Kersseboom R, et al. Somatic thrombopoietin (THPO) gene mutations in childhood myeloid leukemias. *Int J Hematol*. 2015;102(1):140–143. doi:10.1007/s12185-015-1759-3
13. Silvio F, Carlo L, Elena B, Nicoletta B, Daniela F, Roberto M. Transient abnormal myelopoiesis in noonan syndrome. *J Pediatr Hematol Oncol*. 2002;24(9):763–764.
14. Locatelli F, Niemeyer CM. How I treat juvenile myelomonocytic leukemia. *Blood*. 2015;125(7):1083–1090. doi:10.1182/blood-2014-08-550483
15. Rozen L, Huybrechts S, Dedeken L, et al. Transient leukemia in a newborn without down syndrome: Case report and review of the literature. *Eur J Pediatr*. 2014;173(12):1643–1647. doi:10.1007/s00431-013-2163-8
16. Yanase K, Kato K, Katayama N, et al. Transient abnormal myelopoiesis in a cytogenetically normal neonate. *Int J Hematol*. 2010;92(3):527–530. doi:10.1007/s12185-010-0646-1
17. Nakashima MO, Shetty S, Chicka M, Flagg A, Eng C, Cotta CV. Transient abnormal myelopoiesis of a newborn not associated with chromosome 21 abnormalities or GATA1 mutations. *Pediatr Blood Cancer*. 2014. doi:10.1002/pbc.25226
18. van den Berg H, Hopman AH, Kraakman KC, de Jong D. Spontaneous remission in congenital leukemia is not related to (mosaic) trisomy 21: Case presentation and literature review. *Pediatr Hematol Oncol*. 2004;21(2):135–144. doi:10.1080/08880010490273000
19. Mayer JL, Seashore MR, Hajjar FM. Translocation (5;6) associated with spontaneously remitting congenital leukemia. *Cancer Genet Cytogenet*. 1995;81(1):38–41. doi:10.1016/016546089400000X [pii].

SUPPORTING INFORMATION

Additional Supporting Information may be found online in the supporting information tab for this article.